

CAR Recommendations for the Management of Incidental Findings of the Spleen and Nodes in Adults

Canadian Association of Radiologists Journal
1–10

© The Author(s) 2025



Article reuse guidelines:
sagepub.com/journals-permissions
DOI: 10.1177/08465371251346732
journals.sagepub.com/home/caj



Jeffery R. Bird¹, Gary L. Brahm², Christopher I. Fung³,
Wendy Tu³, Isabelle-Jiamin Zheng⁴, and Iain D. C. Kirkpatrick⁵

Abstract

The Canadian Association of Radiologists Incidental Findings Working Group (CAR IFWG) has developed new recommendations for the management of incidental findings of the spleen, lymph nodes, peritoneum, and mesentery, tailored to the Canadian healthcare context. This guidance addresses splenomegaly, focal splenic lesions, splenic artery aneurysms, lymphadenopathy, mesenteric panniculitis, and peritoneal nodules. Building on prior American College of Radiology (ACR) guidance and integrating recent evidence, the CAR IFWG offers a pragmatic approach emphasizing radiologic features, clinical context, and patient risk factors to minimize unnecessary follow-up. The recommendations aim to streamline care, reduce patient anxiety, and support radiologists in distinguishing benign from potentially malignant findings in asymptomatic individuals.

Résumé

Le groupe de travail sur les découvertes fortuites de l'Association canadienne des radiologistes (CAR) a rédigé de nouvelles recommandations adaptées au contexte canadien concernant la prise en charge des lésions fortuites de la rate, des ganglions lymphatiques, du péritoine et du mésentère. Ces recommandations concernent la splénomégalie, les lésions focales de la rate, l'anévrisme de l'artère splénique, les lymphadénopathies, la panniculite mésentérique et les nodules du péritoine. Le groupe de travail s'est inspiré des lignes directrices de l'ACR (American College of Radiology) et des données probantes récentes pour proposer une approche pragmatique fondée sur la prise en compte des caractéristiques radiologiques des lésions, le contexte clinique et les facteurs de risque des patients afin de limiter les examens de suivi inutiles. Ces recommandations visent à rationaliser les soins offerts, à réduire l'anxiété des patients et à aider les radiologistes à distinguer les lésions bénignes des lésions potentiellement malignes chez les patients asymptomatiques.

Keywords

spleen, splenomegaly, lymph nodes, incidental findings, CT, MRI, Practice Guidelines, peritoneal diseases, aneurysm, splenic artery, Canada, risk assessment

Introduction

The Canadian Association of Radiologists (CAR) Incidental Findings Working Group (IFWG) consists of both academic subspecialty and general radiologists tasked with authoring guidelines specific to the Canadian health care system. Guidelines on how to manage incidental renal,¹ hepatobiliary,² pancreatic,³ and musculoskeletal imaging findings⁴ are frequently downloaded resources for both academic and community radiologists. Based on CAR member feedback, the IFWG elected to develop guidelines on splenic and nodal incidental findings. Specific questions posed to the working group were how to screen for splenomegaly, deal with focal splenic lesions, and manage splenic artery aneurysms. Along

¹ Department of Medical Imaging, University of Saskatchewan, Saskatoon, SK, Canada

² Department of Medical Imaging, Schulich School of Medicine and Dentistry, Western University, London, ON, Canada

³ Department of Radiology and Diagnostic Imaging, University of Alberta, Edmonton, AB, Canada

⁴ Department of Diagnostic Imaging, Halton Healthcare, Toronto, ON, Canada

⁵ Department of Radiology, University of Manitoba, Winnipeg, MB, Canada

Corresponding Author:

Iain D. C. Kirkpatrick, Department of Diagnostic Radiology, University of Manitoba, R1-124, St. Boniface General Hospital, 409 Tache Avenue, Winnipeg, Manitoba R2H 2A6, Canada.

Email: ikirkpatrick@sbgh.mb.ca

Table 1. Summary Statements/Summary of Recommendations.

Splenomegaly	A single measurement of >13 cm in maximal diameter is sufficiently sensitive and specific to screen for splenomegaly in adults, recognizing that the positive predictive value for disease has not been determined. Volume calculations can be reserved for when more accuracy is required.
Splenic lesions	No further follow-up for splenic lesions with clearly benign imaging features is necessary. If the lesion is stable in size and appearance for more than a year, the lesion can be considered benign, and no further evaluation or follow-up is necessary. Lesions with clearly suspicious features require MRI, PET/CT, or biopsy depending on the clinical context and degree of suspicion. If an incidental indeterminate splenic mass with no suspicious imaging features is encountered in a patient with no known history of malignancy and no known symptoms, this is unlikely to be clinically significant and no further work-up or follow-up is warranted. In patients with constitutional symptoms (including fever, weight loss, and night sweats), epigastric/left upper quadrant pain, or a history of prior malignancy, the risk of malignancy is low but not negligible and an incidental splenic lesion with indeterminate features should be further evaluated with MRI, PET/CT, or biopsy. Indeterminate splenic lesions in an immunocompromised patient require further evaluation.
Lymph nodes	Incidentally-detected mediastinal and hilar lymph nodes (excepting internal mammary and para-esophageal nodes) less than 15 mm in short axis, in the absence of other concerning features (ie, lack of fatty hilum, heterogeneity, or irregular shape), require no additional workup. Lymph nodes less than 10 mm in short axis within the mesentery, retroperitoneum, and pelvis in the absence of other concerning features, do not require additional workup. A separate size cut-off of 8 mm for gastrohepatic lymph nodes and 6 mm for retrocrural lymph nodes is also endorsed.
Mesenteric lipodystrophy/panniculitis	Patients with CT features of mesenteric panniculitis demonstrating mesenteric soft tissue nodules greater than 10 mm in short-axis, or with associated abdominopelvic lymphadenopathy outside of the mesentery (including retroperitoneum) should undergo further investigation which may include neck and chest CT and/or follow-up abdominal CT in 6 mo. In the absence of these features, there is currently no literature evidence to support routine imaging follow-up in cases of isolated incidental finding of mesenteric panniculitis in patients without a history of cancer or clinical suspicion of malignancy.
Peritoneum	If there is no history of malignancy and no concerning imaging features as outlined above, follow up with imaging in an interval of 3-6 mo could be considered for a solitary or multiple soft tissue nodule if there is diagnostic uncertainty.

with guidance on assessing lymph nodes, the IFWG included the assessment of mesenteric panniculitis/lipodystrophy and peritoneal nodules into this manuscript as well.

Following a comprehensive evaluation of the available literature, all incidental findings and management recommendations were discussed as a group for consensus. For a summary of recommendations, please see Table 1.

While the information and tables presented below are based on the best available scientific evidence, significant gaps in the literature remain. Ultimately, these management recommendations reflect consensus recommendations rather than a fully evidence-based standard of care.

Splenomegaly

Apparent enlargement of the spleen, or splenomegaly, is a common incidental finding in diagnostic imaging. The incidence of splenomegaly is likely inflated by a lack of agreed-upon standard measurements for a normal sized spleen. While pathologic literature suggests an average spleen weight of approximately 150 g for adults,⁵ this measurement is quite dependent on patient body habitus. The radiologic measurement of the spleen similarly is highly variable based upon patient height and weight.⁶ Commonly accepted

measurements of the upper limits of normal splenic length range from 12 to 13 cm.^{7,8} In one large study, 26% of normal Caucasian male patients exceeded a 12 cm single measurement, with 9% measuring >13 cm and 2% measuring >14 cm. In the same study, 6% of normal Caucasian female patients exceeded a single measurement of 12 cm, with 2% measuring >13 cm and none measuring >14 cm.⁶ Although medical calculators can diagnose splenomegaly by correcting for body size, they are cumbersome, requiring knowledge of the patient's height, weight, and gender.⁶ Although the literature suggests that splenic volume calculation may represent the future of spleen measurement,⁷ other studies showing a close correlation between a single largest measurement and total spleen volume^{6,8} favour continuing with the current status quo of providing a single value to represent spleen size. Volume calculations can be referenced to body size when more accuracy is required, particularly to avoid overdiagnosing splenomegaly in larger patients.

Practice Recommendation: A single measurement of >13 cm in maximal diameter is recommended to screen for splenomegaly in adults, recognizing that the positive predictive value for disease has not been determined. Volume calculations can be reserved for when more accuracy is required.

Focal Splenic Lesions

Background

Splenic incidental findings are defined as lesions detected on imaging in the spleen not related to the clinical history. Incidental splenic lesions are less common than in other organs such as liver or kidneys, but increased demand for imaging means that their frequency is rising.⁹ Incidental focal splenic lesions have a wide range of etiologies, ranging from common benign diagnoses (cysts, granulomas, and hemangiomas) to lymphoma or metastases to exceedingly rare primary malignancies such as angiosarcoma. In one study, 1.5% of trauma patients with CT had an incidental splenic lesion¹⁰ and the vast majority are benign.¹¹ Benign lesions are almost always asymptomatic, whereas malignant lesions are very rarely entirely incidental or a solitary isolated finding.¹²

Siewert et al conducted an observational study of 379 patients with splenic masses, finding that 205 (54.1%) had no history of malignancy or symptoms, classifying them as truly incidental. Only 1.0% of these patients (2/205) had malignant masses (ovarian cancer metastasis and lymphoma), and 1 patient had a rapidly growing mass diagnosed as sclerosing angiomatoid nodular transformation of the spleen (SANT).¹³ This raises questions about the necessity of further workup for incidental indeterminate splenic lesions in asymptomatic patients. Malignant masses were found in only 0.6% of patients (2/337) with isolated splenic masses, all being symptomatic, indicating that truly incidental splenic masses are generally not clinically significant. However, 27.6% of patients with constitutional symptoms and no malignancy history had lymphoma, with 25% presenting as isolated splenic involvement. Thus, for patients with constitutional symptoms and an indeterminate splenic mass, further evaluation is warranted. Factors like calcifications, lesion count, and splenic size were not useful in distinguishing benign from malignant lesions.¹⁴

Lymphoma is the most common malignancy of the spleen, either primary or part of diffuse systemic disease.^{12,15} Splenic involvement occurs in approximately 33% of patients with Hodgkins and 30% to 40% in patients with non-Hodgkins Lymphoma.¹⁶ Lymphoma can present in many forms including splenomegaly, diffuse nodules (either in a miliary pattern or larger nodules), or a solitary mass.¹² Primary splenic lymphoma confined only to the spleen $\pm$ perisplenic nodes is very rare, comprising less than 1% of cases, and most patients will present with constitutional symptoms.¹²

In patients with a history of malignancy, isolated splenic metastases are rare, occurring in only 1% of patients in an observational oncologic study¹⁷ or reported in a few case reports.^{18,19} Splenic metastases typically occur due to hematogenous spread and most frequently seen in patients with known or widespread cancer.¹² The most common cancers to metastasize to the spleen are breast, lung, ovarian, stomach, melanoma,⁹ and prostate.²⁰ In a recent series, only 33.8% of splenic masses were found to be malignant even in patients

with a history of malignancy. Furthermore, every patient with splenic metastases had multiple areas of disease involvement,¹³ highlighting that isolated splenic metastases are quite rare.

When a new indeterminate mass is detected in the spleen on ultrasound, there is always the possibility that other metastatic lesions may not be visualized on the scan.⁹ Single or multiple homogeneous hyperechoic splenic masses are statistically likely to be benign hemangiomas, whereas lymphoma is almost always hypoechoic.^{12,21} Unfortunately, splenic metastases have a varied appearance on ultrasound, with approximately 50% appearing hypoechoic but others appearing hyperechoic (especially from colon cancer or melanoma), heterogeneous (either targetoid or mixed hypo- and hyperechoic), or cystic.²² Thus, a hyperechoic splenic lesion on ultrasound cannot necessarily be considered benign and the patient still needs to be managed based on their clinical history or presence of symptoms.

Recommendations

The 2013 American College of Radiology (ACR) recommendations on managing incidental abdominal and pelvic findings provides an algorithm to manage incidental splenic lesions based on broad categories that combined the use of prior imaging and clinical history/risk factors to aid the reporting radiologist.²³ The CAR IFWG built on this algorithm by reviewing subsequently published literature and including lesions detected incidentally on ultrasound (Figure 1).

Clearly benign features of an incidental splenic mass include being completely anechoic on ultrasound²⁴ or homogeneously low attenuation (<20 HU) on CT with no enhancement and smooth margins. A solid lesion can be confidently diagnosed as a hemangioma there is discontinuous, peripheral, centripetal enhancement on CT or MRI, although this is less commonly seen compared to hepatic hemangiomas. These were all considered clearly benign features on the ACR white paper in 2013, and subsequent studies have confirmed that benign lesions are more likely to be cystic, homogenous, and have well-defined borders, and no restricted diffusion on MRI.

Practice Recommendation: No further follow-up for splenic lesions with clearly benign imaging features is necessary.

In contrast, clearly suspicious features of a splenic mass include heterogeneous enhancement, irregular margins, internal necrosis, evidence of splenic parenchymal or vascular invasion, findings in other organs suspicious for malignancy, associated lymphadenopathy, or a mass that is growing. The current literature is sparse in advising what growth rate is suspicious, but it is the view of the IFWG that if a solid lesion grows by more than 5 mm a year, further evaluation is warranted. Mild interval growth in an otherwise benign appearing mass (such as a simple cyst or hemangioma) is not worrisome.

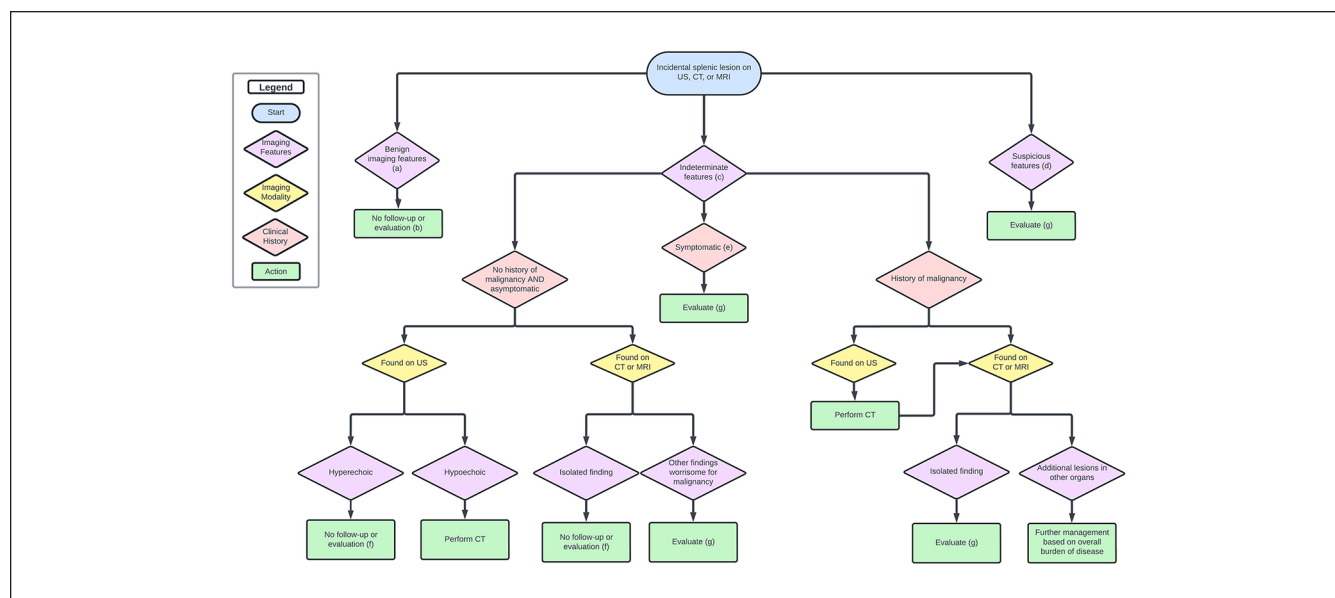

Figure 1. Decision-making algorithm for incidental findings on spleen and nodes.

Note. (a) Benign features include: Completely anechoic on ultrasound, homogenous low attenuating (<20 HU) on CT with no enhancement and smooth margins, and diagnostic features of a hemangioma.

(b) Assuming patient is not immunocompromised.

(c) Indeterminate features: heterogenous, indeterminate attenuation >20 HU on CT, enhancing smooth margins. On US, single or multiple hypoechoic or hyperechoic masses.

(d) Suspicious features include: Heterogeneous enhancement, irregular margins, necrosis, splenic parenchymal or vascular invasion, or new/enlargement from previous imaging. Also includes findings in other organs suspicious for either primary or metastatic disease, and lymphadenopathy.

(e) Symptomatic patients are those with left upper quadrante or epigastric pain or Type B symptoms (Fever, weight loss, night sweats).

Immunocompromised patients prone to opportunistic infections are also considered symptomatic.

(f) If the reporting radiologist is not confident in the accuracy of the patient's clinical history or symptoms, then a follow-up MRI in 6 to 12 months is reasonable.

(g) May consider PET/CT, MRI, or biopsy depending on the circumstances (see text).

For example, hepatic hemangiomas have been shown to normally grow up to 2 mm annually, and this likely occurs in splenic hemangiomas as well. Radiologists should still be aware that if a patient has a growing or new splenic cyst compared to prior scans, it could represent echinococcal disease in endemic areas.^{25,26}

Practice Recommendation: Lesions with clearly suspicious features require MRI, PET/CT, or biopsy depending on the clinical context and degree of suspicion (see below).

If the imaging features of the splenic lesion are not clearly benign or are suspicious as defined above, comparison with prior imaging and the clinical context is essential.

Practice Recommendation: If the lesion is stable in size and appearance for more than a year, the lesion can be considered benign and no further evaluation or follow-up is necessary.¹⁻⁴

Indeterminate splenic lesions are defined as heterogenous, intermediate attenuation >20 HU on CT, or enhancing but with smooth margins. On ultrasound, single or multiple splenic masses that are hypo- or hyperechoic (but not simple cystic) are also considered indeterminate as they have a broad differential including hemangiomas, lymphangiomas, SANTs,

pseudotumors, infection, sarcoidosis, lymphoma, multiple myeloma, sarcoma, or metastasis.^{15,22,27} A hyperechoic incidental lesion on ultrasound requires no further follow-up, but as the likelihood of malignancy is higher with a hypoechoic lesion, the IFWG recommends CT assessment for an indeterminate hypoechoic mass in order to first exclude any other findings worrisome for malignancy.

Practice Recommendation: If an incidental isolated indeterminate splenic mass is found on CT or MR in a patient with no history of malignancy or symptoms, it is unlikely to be clinically significant, and no further evaluation or follow-up is necessary.

Practice Recommendation: In patients with constitutional symptoms (fever, weight loss, night sweats), epigastric or left upper quadrant pain, or a history of prior malignancy, the risk of malignancy is low but not negligible. An incidental indeterminate splenic lesion should be further evaluated with MRI, PET/CT, or biopsy, especially if it may affect patient management.²⁶

If the new splenic lesion(s) are associated with other sites of metastatic involvement, however, they can simply be monitored along with the rest of the metastatic disease or lymphoma on follow-up imaging.²⁶

Practice Recommendation: Indeterminate splenic lesions in an immunocompromised patient require further evaluation.

Further Investigation

The choice between MRI, PET/CT, or biopsy to further evaluate a splenic lesion depends on the clinical context. PET/CT is the most helpful if the primary concern is systemic lymphoma or metastatic disease from a prior malignancy known to be FDG-avid. Otherwise, MRI is helpful in evaluating multiple splenic masses, as lymphangiomas are often mistaken for metastatic disease on other modalities. On MRI, multiple hypointense lesions on all sequences can be seen in granulomatous disease (eg, occurring in 24%–59% of sarcoid patients). Siderotic nodules in cirrhotic patients are also T2-dark and show susceptibility (Gammagandy bodies).²⁸

Most common reasons for splenic biopsy include an indeterminate lesion despite further imaging with MRI, suspected lymphoma and no other accessible sites for biopsy, or a new splenic mass in a patient with a known history of malignancy and no other accessible sites.²⁹ There is a common misconception that splenic biopsy poses an unacceptable risk to the patient. This issue has been well studied and splenic biopsy is an effective and safe procedure for histologic diagnosis of indeterminate splenic lesions with a recent study showing a 91.1% accuracy rate (ie, sufficient material for histologic assessment) a 6.7% risk of minor complications and no reported major complications.³⁰ A meta-analysis and systematic review by McInnes et al in 2011 demonstrated a pooled major complication rate of 2.2% but if the biopsy gauge is kept to under 18G, the major complication rate fell to 1.3%, comparable to the complication rate for liver and renal biopsies.³¹ These findings have been confirmed on subsequent studies, showing a major complication rate of 1% and minor complication rate of 7.2%.³² It is of the opinion of the IFWG that percutaneous splenic biopsy is safe and effective for working up indeterminate splenic lesions.

Splenic Artery Aneurysms

The estimated incidence of splenic artery aneurysms is 0.8%³³ but the frequency will likely increase with the expanding use of diagnostic imaging in the aging population. Approximately 80% of splenic artery aneurysms are found incidentally³⁴ and are the most common visceral artery aneurysm.³³ Chronic liver disease leading to portal hypertension and pregnancy are the most significant risk factors for developing a splenic artery aneurysm and also the leading risk factor for rupture³⁵ with a mortality rate between 25% and 70%.³⁴ In light of this, the Society of Vascular Surgery has produced clinical practice guidelines for managing visceral artery aneurysms.³⁶ These guidelines recommend that patients with an incidental splenic artery aneurysm ≥ 3 cm and any pregnant patient or patient

with increased risk of rupture (patients with portal hypertension, those requiring liver transplant, or patients with a splenic artery aneurysm felt to be non-degenerative/atherosclerotic, such as a mycotic aneurysm or pancreatitis-related pseudoaneurysm) with an incidental splenic artery aneurysm of any size should be referred to vascular surgery for management. By contrast, the Cardiovascular and Interventional Radiological Society of Europe (CIRSE) recommends that splenic artery aneurysms ≥ 2 cm, aneurysms showing growth of >0.5 cm/year, or aneurysms felt to be non-degenerative (saccular morphology or any other suggestion of a mycotic or pancreatitis-related etiology) should be referred to an endovascular specialist for consideration of treatment.³⁷ The Working Group endorses the 2024 CIRSE recommendations, which are closely aligned with current Canadian interventional radiology practice patterns. A patient with a <2 cm splenic artery aneurysm or with significant comorbidities to treatment can be followed with CT or MR angiography every 12 months. Ultrasound can be considered for follow-up if the aneurysm is well seen, and the radiologist is confident that any change in the aneurysm will be detected. There is no published literature addressing when it may be safe to discontinue follow-up for a splenic artery aneurysm, but the IFWG recommends that radiologists discuss this with their local vascular specialist when an aneurysm <2 cm demonstrates ongoing imaging stability.

Practice Recommendation: Splenic artery aneurysms ≥ 2 cm, or any aneurysm with features suspicious for a pseudoaneurysm should be referred to interventional radiology (or other endovascular specialist) for consideration of treatment. Aneurysms <2 cm can be followed for growth annually with CT or MR angiography, with discontinuation of follow-up made in consultation with a vascular specialist after a period of ongoing stability.

Nodes

When assessing a lymph node, it is important to assess the size as well as other features such as shape, presence of a fatty hilum, and calcification. There is considerable overlap in size and morphologic features of benign and malignant lymph nodes. Benign lymph nodes usually have a smooth, circumscribed margin, and homogeneous signal intensity and enhancement with a fatty hilum. Calcification is most commonly a result of a benign process such as granulomatous infection or sarcoidosis but can be seen with treated lymphoma or certain malignancies such as mucinous tumours, papillary thyroid cancer, osteosarcoma, or chondrosarcoma. In addition, it is important to assess the remainder of the scan to determine if there is other evidence of malignancy or a cause for reactive lymph nodes.

The following recommendations are specifically for patients with no known or suspected malignancy or lymphoproliferative disorder. All size measurements should be based on shortest axis in any plane.

Mediastinal and hilar lymph nodes are frequently enlarged and reactive in the setting of various diseases including pneumonia, emphysema, interstitial lung disease, congestive heart failure, and sarcoidosis. One study demonstrated that isolated lymph nodes less than 15 mm in short axis were always reactive.³⁸ This 15 mm cutoff was also adopted by the ACR Incidental Findings Committee.^{39,40} The CAR IFWG generally cosigns this recommendation, but asserts that internal mammary and para-esophageal nodes are seen sufficiently infrequently as benign incidental findings that these should be excluded from the statement. Radiologists should consider the possibility of incidental breast pathology when internal mammary nodes >5 mm in the long axis are seen.^{41,42} Paraesophageal nodes >5 mm in the short axis or clusters of ≥ 3 paraesophageal nodes should raise the possibility of underlying esophageal pathology.

Practice Recommendation: Incidentally detected mediastinal and hilar lymph nodes (excepting internal mammary and para-esophageal nodes) less than 15 mm in short axis, in the absence of other concerning features (ie, lack of fatty hilum, heterogeneity, or irregular shape), require no additional workup.

With respect to intra-abdominal lymph nodes, there is poor evidence and a lack of consensus in the literature as to a specific cut-off that warrants further evaluation.

Practice Recommendation: Lymph nodes less than 10 mm in short axis within the mesentery, retroperitoneum, and pelvis in the absence of other concerning features, do not require additional workup. A separate size cut-off of 8 mm for gastrohepatic lymph nodes and 6 mm for retrocrural lymph nodes is also endorsed.⁴³

For larger lymph nodes, it is crucial to evaluate the clinical history and imaging for other causes of potential reactive lymph nodes, such as infectious or inflammatory bowel disease, liver disease, or autoimmune conditions. **In the setting of chronic liver disease, the portocaval and portahepatic lymph nodes may be reactively enlarged up to 3 cm in short axis.**⁴⁴

For incidentally detected enlarged lymph nodes with concerning features and no clear cause, compare with prior imaging if available. Nodes stable for at least 1 year can be deemed benign, with no further workup needed. If nodes have increased in size, further evaluation with biopsy or imaging (PET/CT or CT to check for other nodes or primary malignancy elsewhere) is advised. Without prior imaging, correlate with clinical or laboratory signs of potential malignancy, particularly lymphoproliferative disorders.

For enlarged gastrohepatic nodes (≥ 8 mm) and retrocrural nodes (≥ 6 mm), consider upper endoscopy to rule out esophageal or gastric cancer. For enlarged mediastinal or hilar nodes (≥ 15 mm) and retroperitoneal, mesenteric, or pelvic nodes (≥ 10 mm), a follow-up CT in 3 to 6 months may be useful if there are no clinical concerns. If stable, a follow-up CT at 12 months is recommended. In cases of significant

concern for metastatic or lymphoproliferative disease, consider a full-body CT to rule out additional disease.

Further evaluation with PET/CT is not universally recommended in cases of incidentally detected lymphadenopathy, because reactive lymph nodes may also demonstrate increased FDG uptake and may result in further diagnostic confusion.⁴⁵ PET may be advised for suspected lymphoproliferative disorders or to identify a nonvisualized primary malignancy; it can also help determine the optimal biopsy site.

The use of MR diffusion weighted imaging (DWI) has been shown to be a useful tool in some settings in evaluating for metastatic lymph nodes, particularly in the setting of certain known malignancies such as in prostate, cervical, and colorectal cancer. While few studies have assessed its utility in incidental lymphadenopathy, DWI may assist in differentiating between benign and malignant lymph nodes.⁴⁶ Thus, if lymph nodes are incidentally discovered on MRI and DWI was performed, the ADC map should be subjectively evaluated and nodes showing restricted diffusion should be treated with a higher index of suspicion.

Mesenteric Lipodystrophy/Panniculitis

Mesenteric panniculitis (also known as “sclerosing mesenteritis,” “retractile mesenteritis,” “mesenteric lipodystrophy,” or “mesenteric fibrosis”) is a chronic idiopathic inflammation of the mesenteric fat leading to varying degrees of inflammation and fibrosis.⁴⁷⁻⁵¹ Some potential etiologies include trauma, previous surgery, autoimmune disorders, cancer, and ischemia of the mesentery.⁴⁷⁻⁵¹ There are conflicting reports regarding its prevalence, ranging from 0.16% to 7.8%.^{47,48,52} Most studies show a male predominance with a ratio of 2:1^{50,51} and it is most commonly seen in fifth to seventh decade of life.^{47,48,50,51}

While the majority of patients are asymptomatic, some patients will complain of abdominal and flank pain (30%-70%), systemic symptoms such as fever and malaise, weight loss (20%-23%), nausea, vomiting, change in bowel habits (25%), and a palpable mass.^{47,48,51} The duration of symptoms in one study population ranged from 3 weeks to 2 years.⁵² A very small subset of patients may have a chronic debilitating course or bowel obstruction requiring surgical and medical intervention.⁵¹

CT findings of mesenteric panniculitis include mass-like stranding of the mesenteric fat typically at the root of the small bowel mesentery (“misty mesentery sign”), often encapsulated by a pseudocapsule and with associated mesenteric soft tissue nodules within the encapsulated area of fat stranding. Additional characteristic features include “fat ring” or “fat halo” sign (ring of clear fat without stranding surrounding the mesenteric soft tissue nodules), and intact vessels crossing the fatty mass.^{47-49,53} In the fibrotic-predominant type, fibrosis and retraction of the bowel and mesenteric vasculature, known as “retractile mesenteritis,” can

lead to bowel obstruction and submucosal edema due to vascular encasement or thrombosis.^{48,49,51,54} On MRI, the fat stranding is typically hypointense to mesenteric fat on T1 and T2-weighted imaging, slightly hyperintense on T2 fat-saturated images and it does not demonstrate diffusion restriction. In the fibrotic-predominant type, the fibrosis is T1 and T2 hypointense.^{48,49}

Although mesenteric panniculitis itself is a non-malignant disease, its imaging appearance may mimic lymphoproliferative disease or metastatic lymphadenopathy.^{47,54} The most important differential diagnosis is lymphoma which may have the same appearance as mesenteric panniculitis. The “fat ring sign” (preservation of a ring of normal fat around vessels and nodes in the affected area) was historically described as a specific feature, but this has subsequently been seen in lymphoproliferative disease.^{49,53,55} The fibrosis-predominant type can present as a mesenteric retractile mass with calcifications, indistinguishable from carcinoid and desmoid tumours, and biopsy may be required in these cases.^{48,49,53}

A 2015 systemic review of 675 articles, of which only 14 were eligible, failed to find a single study showing an association between mesenteric panniculitis and subsequent malignancy with certainty due to selection bias, incomplete follow-up and lack of methodological consistency.⁵⁴

Two large retrospective studies involving over 3000 consecutive CT examinations at academic centres yielded opposite results on the relationship between mesenteric panniculitis and malignancy. In both study populations, 48% to 60% of the abdominal CTs were performed for malignancy staging or had known cancer at the time of imaging. One found a strong association between mesenteric panniculitis and current or future malignancy, and the other found no association.^{47,56} In a systematic review, 38% of reported patients had known underlying malignancy at the time of the diagnosis of mesenteric panniculitis.⁵⁴ The prevalence of pre-existing cancer in these studies creates a significant confounder in determining the risk of malignancy and their results cannot necessarily be applied to patients without such a history, which is the clinical scenario most often encountered by radiologists.

A retrospective study of 444 patients with imaging features of mesenteric panniculitis identified 2 CT features predictive of malignancy: (1) large soft tissue nodules with a short axis diameter greater than 10 mm within the mesenteric panniculitis, and (2) lymphadenopathy in another abdominopelvic region. Using both criteria yielded a sensitivity of 100% and specificity of 99% for identifying underlying malignancy. Notably, only 1% (5 patients) were diagnosed with new malignancies during follow-up, all of which were low-grade B-cell lymphomas. However, the follow-up period was relatively short.⁵⁵

F-18 FDG PET/CT can be helpful in distinguishing mesenteric panniculitis from neoplastic disease mimicking mesenteric panniculitis. Lack of uptake on PET has been found to have a high diagnostic accuracy in excluding malignancy, although increased uptake on PET does not reliably

distinguish malignancy from mesenteric panniculitis as both may show activity.⁵⁷

Practice Recommendation: Patients with CT features of mesenteric panniculitis demonstrating mesenteric soft tissue nodules greater than 10 mm in short-axis, or with associated abdominopelvic lymphadenopathy outside of the mesentery (including retroperitoneum) should undergo further investigation which may include neck and chest CT and/or follow-up abdominal CT in 6 months. In the absence of these features, there is currently no evidence to support routine imaging follow-up in cases of isolated incidental finding of mesenteric panniculitis in patients without a history of cancer or clinical suspicion of malignancy.

Peritoneum

Peritoneal nodules frequently raise concern for metastatic disease (carcinomatosis) but a variety of other conditions may present as mimics. Concerning features for an incidental peritoneal nodule seen on CT or MRI include irregular margins, multiple nodules, a background of hazy peritoneal fat, or a history of malignancy; the presence of any of these necessitates immediate management.

The possibility of a primary tumour elsewhere must be considered. If there is no evidence of a primary and the size is larger than 1 cm, consider PET/biopsy of the nodule if this changes clinical management. If size is less than 1 cm, either short-term (≤ 3 months) follow-up or surgical consultation and laparoscopy should be considered for diagnosis depending on the morphology and index of suspicion. Especially important primary cancers to consider and to assess for peritoneal spread include appendiceal/gastrointestinal, pancreatic, or gynecologic cancers.

Small solid soft tissue nodules without otherwise concerning morphology and no history of malignancy may represent benign conditions or small reactive lymph nodes, and imaging stability is a key feature to assess. Guidance on how to approach a solitary peritoneal nodule is minimal, but the IFWG feels that imaging stability of over 12 months is consistent with a benign etiology. Some possibilities include tumour-like conditions such as fibrosis/fibromatosis, endometriosis, leiomyomatosis, extramedullary hematopoiesis, or splenosis.⁵⁸ Other conditions to consider include dropped gallstones or retained surgical material.

Practice Recommendation: If there is no history of malignancy and no concerning imaging features as outlined above, follow up with imaging in an interval of 3 to 6 months could be considered for a solitary or multiple soft tissue nodule if there is diagnostic uncertainty.

The peritoneal cavity usually contains 50 to 75 mL of clear free fluid which serves as a lubricant to the tissues.⁵⁹ Free fluid is a common imaging finding, with multiple studies demonstrating the presence of small amounts of free fluid to be physiologic in both men and women, even in setting of

trauma. In a large retrospective study, a small amount of isolated pelvic free fluid was found in 4.9% (49 of 1000) of male patients with blunt trauma who did not have an undiagnosed bowel and/or mesenteric injury, with “small” defined as fluid seen on 5 or fewer contiguous 5-mm-thick sections or a mean volume of 2.3 mL.⁶⁰ Although it is commonly accepted that premenopausal female patients will often have a small amount of physiologic free fluid (up to 38% of premenopausal females),⁶¹ various studies have now documented physiologic fluid in male and post-menopausal female patients. A small ultrasound study targeting healthy male volunteers found free fluid in 4 of the 10 volunteers.⁶² Another study employing pelvic MRI concluded that peritoneal fluid of less than 10 mL is not clinically significant in men and postmenopausal women, with peritoneal fluid identified in 3.8% (39 of 1017) of healthy men and 16.8% (52 of 310) of healthy post-menopausal women.⁶³

Practice Recommendation: Small amounts of free fluid can occur as an incidental finding can occur in both men and women and should not prompt further investigation if <10 mL.

Abnormal free fluid has multiple causes including infection, inflammation, and malignancy. The clinical context is important to consider, such as any history of cirrhosis, trauma, hemorrhage, infection, and malignancy. In the setting of malignancy with new ascites, the finding would be concerning for malignant peritoneal involvement and a careful examination for associated peritoneal nodules would be important to perform.

Another common condition involving the peritoneum is fat necrosis, resulting from adipose tissue infarction due to traumatic or ischemic injury. This leads to organized fat necrosis surrounded by a fibrous capsule, isolating it from surrounding tissue. Epiploic appendagitis and omental infarcts are common examples that can cause abdominal pain. Additionally, pancreatitis may release lipolytic enzymes, leading to nodular saponified fat. On imaging, fat necrosis appears as a central fatty core with possible inflammation and calcifications. Encapsulated fat rarely shows mild mass effect without invading or displacing adjacent organs.⁶⁴ Clinical findings that may indicate fat necrosis instead of malignancy include focal tenderness at palpation of the area and a history of surgery or trauma. Fat infarction can also be infected, which may demonstrate stranding surrounding the area of fat or presentation with infectious symptoms. The diagnosis of fat necrosis may be influenced by the clinical history, specifically evidence of pain, malignancy, surgery, or trauma. Imaging features suggesting liposarcoma would include invasion of adjacent organs, mass effect, and an increase in size over time. The presence of thick moderately or markedly enhancing septa (>2mm) within a fatty mass would also raise concern for liposarcoma.⁶⁵ Fat necrosis should not invade or displace other structures, and if anything only decreases in size with time. Nodular appearing non-fatty areas may appear in both fat necrosis and liposarcoma. In the

context of encapsulated fat necrosis mimicking a malignant entity such as liposarcoma, short term imaging follow-up in 3 to 6 months may be required for differentiation.

Practice Recommendation: A fatty mass that increases in size over time, shows mass effect on or invasion of adjacent organs, or contains enhancing septations should raise concern for liposarcoma rather than fat necrosis.

Acknowledgments

The authors would like to acknowledge and thank the CAR members who provided their feedback and peer review during the preparation of these guidelines.

Declaration of Conflicting Interests

The author(s) declared no potential conflicts of interest with respect to the research, authorship, and/or publication of this article.

Funding

The author(s) received no financial support for the research, authorship, and/or publication of this article.

ORCID iDs

Christopher I. Fung   <https://orcid.org/0000-0001-7516-8631>

Wendy Tu   <https://orcid.org/0000-0003-1133-6047>

Iain D. C. Kirkpatrick   <https://orcid.org/0000-0001-8951-5016>

References

1. Kirkpatrick IDC, Brahm GL, Mnatzakanian GN, Hurrell C, Herts BR, Bird JR. Recommendations for the management of the incidental renal mass in adults: endorsement and adaptation of the 2017 ACR Incidental Findings Committee White Paper by the Canadian Association of Radiologists Incidental Findings Working Group. *Can Assoc Radiol J*. 2019;70(2):125-133. doi:10.1016/j.carj.2019.03.002
2. Bird JR, Brahm GL, Fung C, Sebastian S, Kirkpatrick IDC. Recommendations for the management of incidental hepatobiliary findings in adults: endorsement and adaptation of the 2017 and 2013 ACR Incidental Findings Committee White Papers by the Canadian Association of Radiologists Incidental Findings Working Group. *Can Assoc Radiol J*. 2020;71(4):437-447. doi:10.1177/0846537120928349
3. Fung CI, Bigam DL, Wong CKW, et al. Recommendations for the management of incidental pancreatic findings in adults by the Canadian Association of Radiologists Incidental Findings Working Group. *Can Assoc Radiol J*. 2022;73(2):312-319. doi:10.1177/08465371211021079
4. Di Primio G, Boyd GJ, Fung CI, et al. Recommendations for the management of incidental musculoskeletal findings on MRI and CT. *Can Assoc Radiol J*. 2023;74(3):514-525. doi:10.1177/08465371231152151
5. Sprogø-Jakobsen S, Sprogø-Jakobsen U. The weight of the normal spleen. *Forensic Sci Int*. 1997;88(3):215-223. doi:10.1016/S0379-0738(97)00103-5
6. Chow KU, Luxembourg B, Seifried E, Bonig H. Spleen size is significantly influenced by body height and sex: establishment of normal values for spleen size at US with a cohort of

- 1200 healthy individuals. *Radiology*. 2016;279(1):306-313. doi:10.1148/radiol.2015150887
7. Sjoberg BP, Menias CO, Lubner MG, Mellnick VM, Pickhardt PJ. Splenomegaly: a combined clinical and radiologic approach to the differential diagnosis. *Gastroenterol Clin North Am*. 2018;47(3):643-666. doi:10.1016/j.gtc.2018.04.009
8. Bezerra AS, D'Ippolito G, Faintuch S, Szejnfeld J, Ahmed M. Determination of splenomegaly by CT: is there a place for a single measurement? *AJR Am J Roentgenol*. 2005;184(5):1510-1513. doi:10.2214/ajr.184.5.01841510
9. Corvino A, Granata V, Tafuri D, Cocco G, Catalano O. Incidental focal spleen lesions: integrated imaging and pattern recognition approach to the differential diagnosis. *Diagnostics (Basel)*. 2023;13(15):2536. doi:10.3390/diagnostics13152536
10. Ahmed S, Horton KM, Fishman EK. Splenic incidentalomas. *Radiol Clin North Am*. 2011;49(2):323-347. doi:10.1016/j.rcl.2010.11.001
11. Paluska TR, Sise MJ, Sack DI, Sise CB, Egan MC, Biondi M. Incidental CT findings in trauma patients: incidence and implications for care of the injured. *J Trauma*. 2007;62(1):157-161. doi:10.1097/01.ta.0000249129.63550.cc
12. Kim N, Auerbach A, Manning MA. Algorithmic approach to the splenic lesion based on radiologic-pathologic correlation. *Radiographics*. 2022;42(3):683-701. doi:10.1148/rg.210071
13. Siewert B, Millo NZ, Sahi K, et al. The incidental splenic mass at CT: does it need further work-up? An observational study. *Radiology*. 2018;287(1):156-166. doi:10.1148/radiol.2017170293
14. Abrishami A, Khalili N, Kooraki S, Abrishami Y, Grenacher L, Kauczor HU. Evaluation of cross-sectional imaging features that aid in the differentiation of benign and malignant splenic lesions. *Eur J Radiol*. 2021;136:109549. doi:10.1016/j.ejrad.2021.109549
15. Thippavong S, Duigenan S, Schindera ST, Gee MS, Philips S. Nonneoplastic, benign, and malignant splenic diseases: cross-sectional imaging findings and rare disease entities. *AJR Am J Roentgenol*. 2014;203(2):315-322. doi:10.2214/AJR.13.11777
16. Saboo SS, Krajewski KM, O'Regan KN, et al. Spleen in haematological malignancies: spectrum of imaging findings. *Br J Radiol*. 2012;85(1009):81-92. doi:10.1259/bjr/31542964
17. Sauer J, Sobolewski K, Dommisch K. Splenic metastases—not a frequent problem, but an underestimate location of metastases: epidemiology and course. *J Cancer Res Clin Oncol*. 2009;135(5):667-671. doi:10.1007/s00432-008-0502-3
18. Furukawa N. Solitary splenic metastasis of ovarian cancer. *Arch Gynecol Obstet*. 2007;275(6):499-502. doi:10.1007/s00404-006-0274-4
19. Koh YS, Kim JC, Cho CK. Splenectomy for solitary splenic metastasis of ovarian cancer. *BMC Cancer*. 2004;4:96. doi:10.1186/1471-2407-4-96
20. Compérat E, Bardier-Dupas A, Camparo P, Capron F, Charlotte F. Splenic metastases: clinicopathologic presentation, differential diagnosis, and pathogenesis. *Arch Pathol Lab Med*. 2007;131(6):965-969. doi:10.5858/2007-131-965-SMCPDD
21. Caremani M, Occhini U, Caremani A, et al. Focal splenic lesions: US findings. *J Ultrasound*. 2013;16(2):65-74. doi:10.1007/s40477-013-0014-0
22. Choi G, Kim KA, Lee J, et al. Ultrasonographic atlas of splenic lesions. *Ultrasonography*. 2022;41(2):416-429. doi:10.14366/usg.21189
23. Heller MT, Harisinghani M, Neitlich JD, Yeghiayan P, Berland LL. Managing incidental findings on abdominal and pelvic CT and MRI, part 3: white paper of the ACR Incidental Findings Committee II on splenic and nodal findings. *J Am Coll Radiol*. 2013;10(11):833-839. doi:10.1016/j.jacr.2013.05.020
24. Thut D, Smolinski S, Morrow M, et al. A diagnostic approach to splenic lesions. *Appl Radiol*. 2017;46(2):7-22. doi:10.37549/AR2357
25. Hasan HY, Hinshaw JL, Borman EJ, Gegios A, Levenson G, Winslow ER. Assessing normal growth of hepatic hemangiomas during long-term follow-up. *JAMA Surg*. 2014;149(12):1266-1271. doi:10.1001/jamasurg.2014.477
26. Wei PK, Lee KS, Siewert B. Incidental splenic findings on cross-sectional imaging. *Radiol Clin North Am*. 2021;59(4):603-616. doi:10.1016/j.rcl.2021.03.009
27. Trenker C, Görg C, Freeman S, et al. WFUMB position paper-incidental findings, how to manage: spleen. *Ultrasound Med Biol*. 2021;47(8):2017-2032. doi:10.1016/j.ultrasmed-bio.2021.03.032
28. Palas J, Matos AP, Ramalho M. The spleen revisited: an overview on magnetic resonance imaging. *Radiol Res Pract*. 2013;2013:219297. doi:10.1155/2013/219297
29. John S, Shabana W, Salameh JP, McInnes MDF. Percutaneous image-guided biopsy of the spleen: experience at a single tertiary care center. *Can Assoc Radiol J*. 2021;72(2):311-316. doi:10.1177/0846537120903692
30. Sangiorgio VFI, Rizvi H, Padayatty J, et al. Radiologically guided percutaneous core needle biopsy of the spleen: a reliable and safe diagnostic procedure for neoplastic and reactive conditions. *Histopathology*. 2021;78(7):1051-1055. doi:10.1111/his.14327
31. McInnes MDF, Kielar AZ, Macdonald DB. Percutaneous image-guided biopsy of the spleen: systematic review and meta-analysis of the complication rate and diagnostic accuracy. *Radiology*. 2011;260(3):699-708. doi:10.1148/radiol.11110333
32. Olson MC, Atwell TD, Harmsen WS, et al. Safety and accuracy of percutaneous image-guided core biopsy of the spleen. *AJR Am J Roentgenol*. 2016;206(3):655-659. doi:10.2214/AJR.15.15125
33. Khosa F, Krinsky G, Macari M, Yucel EK, Berland LL. Managing incidental findings on abdominal and pelvic CT and MRI, Part 2: white paper of the ACR Incidental Findings Committee II on vascular findings. *J Am Coll Radiol*. 2013;10(10):789-794. doi:10.1016/j.jacr.2013.05.021
34. Lim HJ. A review of management options for splenic artery aneurysms and pseudoaneurysms. *Ann Med Surg*. 2020;59:48-52. doi:10.1016/j.amsu.2020.08.048
35. Rocha DM, Brasil LM, Lamas JM, Luz GVS, Bacelar SS. Evidence of the benefits, advantages and potentialities of the structured radiological report: an integrative review. *Artif Intell Med*. 2020;102:101770. doi:10.1016/j.artmed.2019.101770
36. Chaer RA, Abularrage CJ, Coleman DM, et al. The Society for Vascular Surgery clinical practice guidelines on the management of visceral aneurysms. *J Vasc Surg*. 2020;72(1):3S-39S. doi:10.1016/j.jvs.2020.01.039
37. Rossi M, Krokidis M, Kashef E, Peynircioglu B, Tipaldi MA. CIRSE standards of practice for the endovascular treatment of visceral and renal artery aneurysms and pseudoaneurysms. *Cardiovasc Intervent Radiol*. 2024;47(1):26-35. doi:10.1007/s00270-023-03620-w

38. Evison M, Crosbie PAJ, Morris J, Martin J, Barber PV, Booton R. A study of patients with isolated mediastinal and hilar lymphadenopathy undergoing EBUS-TBNA. *BMJ Open Respir Res.* 2014;1(1):e000040. doi:10.1136/bmjresp-2014-000040
39. Munden RF, Carter BW, Chiles C, et al. Managing incidental findings on thoracic CT: mediastinal and cardiovascular findings. A white paper of the ACR Incidental Findings Committee. *J Am Coll Radiol.* 2018;15(8):1087-1096. doi:10.1016/j.jacr.2018.04.029
40. Munden RF, Black WC, Hartman TE, et al. Managing incidental findings on thoracic CT: lung findings. A white paper of the ACR Incidental Findings Committee. *J Am Coll Radiol.* 2021;18(9):1267-1279. doi:10.1016/j.jacr.2021.04.014
41. Mack M, Chetlen A, Liao J. Incidental internal mammary lymph nodes visualized on screening breast MRI. *AJR Am J Roentgenol.* 2015;205(1):209-214. doi:10.2214/AJR.14.13586
42. Samreen N, Moy L, Lee CS. Architectural distortion on digital breast tomosynthesis: management algorithm and pathological outcome. *J Breast Imaging.* 2020;2(5):424-435. doi:10.1093/jbri/wbaa034
43. Dorfman RE, Alpern MB, Gross BH, Sandler MA. Upper abdominal lymph nodes: criteria for normal size determined with CT. *Radiology.* 1991;180(2):319-322. doi:10.1148/radiology.180.2.2068292
44. Dodd GD, Baron RL, Oliver JH, Federle MP, Baumgartel PB. Enlarged abdominal lymph nodes in end-stage cirrhosis: CT-histopathologic correlation in 507 patients. *Radiology.* 1997;203(1):127-130. doi:10.1148/radiology.203.1.9122379
45. Stigt JA, Boers JE, Oostdijk AH, van den Berg JWK, Groen HJM. Mediastinal incidentalomas. *J Thorac Oncol.* 2011;6(8):1345-1349. doi:10.1097/JTO.0b013e31821d41c8
46. Santos FS, Verma N, Watte G, et al. Diffusion-weighted magnetic resonance imaging for differentiating between benign and malignant thoracic lymph nodes: a meta-analysis. *Radiol Bras.* 2021;54(4):225-231. doi:10.1590/0100-3984.2020.0084
47. Van Putte-Katier N, Van Bommel EFH, Elgersma OE, Hendriks TR. Mesenteric panniculitis: prevalence, clinico-radiological presentation and 5-year follow-up. *Br J Radiol.* 2014;87(1044):20140451. doi:10.1259/bjr.20140451
48. Buragina G, Magenta Biasina A, Carrafiello G. Clinical and radiological features of mesenteric panniculitis: a critical overview. *Acta Biomed.* 2019;90(4):411-422. doi:10.23750/abm.v90i4.7696
49. McLaughlin PD, Filippone A, Maher MM. The "misty mesentery": mesenteric panniculitis and its mimics. *AJR Am J Roentgenol.* 2013;200(2):W116-W123. doi:10.2214/AJR.12.8493
50. Sharma A, McDermott S, Mathisen DJ, Shepard JAO. Preoperative localization of lung nodules with fiducial markers: feasibility and technical considerations. *Ann Thorac Surg.* 2017;103(4):1114-1120. doi:10.1016/j.athoracsurg.2016.09.112
51. Akram S, Pardi DS, Schaffner JA, Smyrk TC. Sclerosing mesenteritis: clinical features, treatment, and outcome in ninety-two patients. *Clin Gastroenterol Hepatol.* 2007;5(5):589-596; quiz 523-524. doi:10.1016/j.cgh.2007.02.032
52. Daskalogiannaki M, Voloudaki A, Prassopoulos P, et al. CT evaluation of mesenteric panniculitis: prevalence and associated diseases. *AJR Am J Roentgenol.* 2000;174(2):427-431. doi:10.2214/ajr.174.2.1740427
53. Horton KM, Lawler LP, Fishman EK. CT findings in sclerosing mesenteritis (panniculitis): spectrum of disease. *Radiographics.* 2003;23(6):1561-1567. doi:10.1148/rg.1103035010
54. Halligan S, Plumb A, Taylor S. Mesenteric panniculitis: systematic review of cross-sectional imaging findings and risk of subsequent malignancy. *Eur Radiol.* 2016;26(12):4531-4537. doi:10.1007/s00330-016-4298-2
55. Grégory J, Dana J, Yang I, et al. CT features associated with underlying malignancy in patients with diagnosed mesenteric panniculitis. *Diagn Interv Imaging.* 2022;103(9):394-400. doi:10.1016/j.diii.2022.06.009
56. Protin-Catteau L, Thiéfin G, Barbe C, Jolly D, Soyer P, Hoeffel C. Mesenteric panniculitis: review of consecutive abdominal MDCT examinations with a matched-pair analysis. *Acta Radiol.* 2016;57(12):1438-1444. doi:10.1177/0284185116629829
57. Zissin R, Metser U, Hain D, Even-Sapir E. Mesenteric panniculitis in oncologic patients: PET-CT findings. *Br J Radiol.* 2006;79(937):37-43. doi:10.1259/bjr/29320216
58. Miguez González J, Calaf Forn F, Pelegrí Martínez L, et al. Primary and secondary tumors of the peritoneum: key imaging features and differential diagnosis with surgical and pathological correlation. *Insights Imaging.* 2023;14:115. doi:10.1186/s13244-023-01417-6
59. Rumack CM, Levine D. *Diagnostic Ultrasound.* 2017; 5th ed. Elsevier.
60. Yu J, Fulcher AS, Wang DB, et al. Frequency and importance of small amount of isolated pelvic free fluid detected with multidetector CT in male patients with blunt trauma. *Radiology.* 2010;256(3):799-805. doi:10.1148/radiol.10091903
61. Davis JA, Gosink BB. Fluid in the female pelvis: cyclic patterns. *J Ultrasound Med.* 1986;5(2):75-79. doi:10.7863/jum.1986.5.2.75
62. Brown SE, Dubbins PA. Detection of free intraperitoneal fluid in healthy young men. *J Ultrasound Med.* 2012;31(10):1527-1530. doi:10.7863/jum.2012.31.10.1527
63. Yoshikawa T, Hayashi N, Maeda E, et al. Peritoneal fluid accumulation in healthy men and postmenopausal women: evaluation on pelvic MRI. *AJR Am J Roentgenol.* 2013;200(6):1181-1185. doi:10.2214/AJR.12.9645
64. Kamaya A, Federle MP, Desser TS. Imaging manifestations of abdominal fat necrosis and its mimics. *Radiographics.* 2011;31(7):2021-2034. doi:10.1148/rg.317115046
65. Ohguri T, Aoki T, Hisaoka M, et al. Differential diagnosis of benign peripheral lipoma from well-differentiated liposarcoma on MR imaging: is comparison of margins and internal characteristics useful? *AJR Am J Roentgenol.* 2003;180(6):1689-1694. doi:10.2214/ajr.180.6.1801689